

CASE SUMMARY: 35 YEAR-OLD FEMALE DIAGNOSED WITH BILATERAL AVN OF HIP JOINT

Fig-1 Pre-op X-ray: Bilateral Hip AVN (2011)



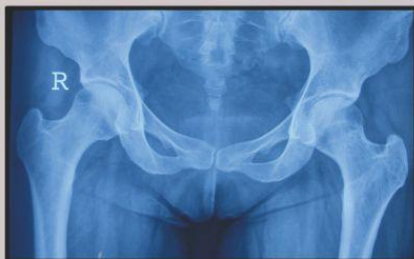

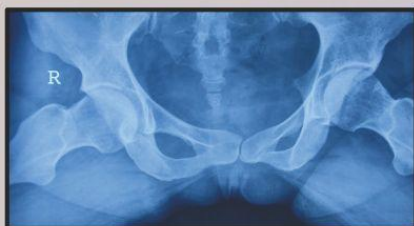

➡ Bilateral Hip AVN detected

Fig-2 14-year Post-op X-ray (2025)



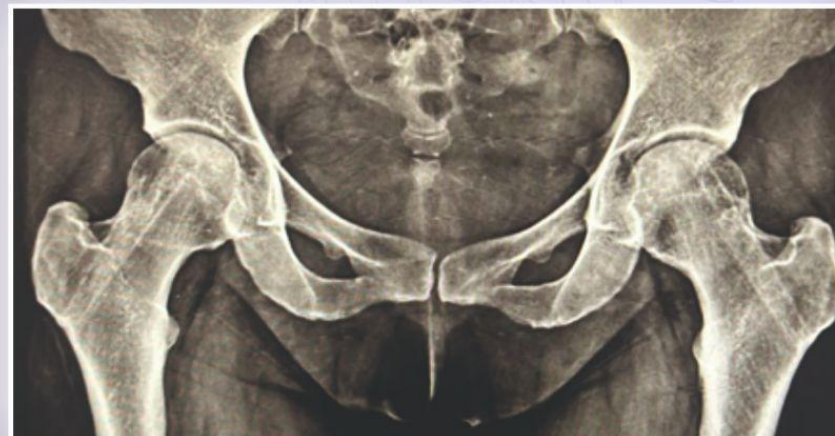

- ➡ Patient able to perform all physical activities
- ➡ Femoral head sphericity maintained; No progression of disease
- ➡ New bone formation observed.



DR. H. P. BHALODIYA
MBBS, M.S. (Orthopedics)

Saviour Hospital, Sardar Patel Stadium Road,
Navrangpura, Ahmedabad, Gujarat.

**Special thanks to
Dr. H. P. Bhalodiya
for sharing
this case report!**

